# **ORIGINAL ARTICLE**

# Clinical Presentation, Radiological Features, and Treatment Response of Basal Ganglia Germinoma: Case Series

## JCX Chan, TW Yeung, HY Lau, CB Tan, YC Wong, JCW Siu

Department of Radiology, Tuen Mun Hospital, Tuen Mun, Hong Kong

### ABSTRACT

**Objective:** To evaluate the clinical presentation, radiological features, and treatment response of basal ganglia germinoma upon retrospective review of five patients.

**Methods:** From 2007 to 2015, five patients had histological diagnosis of basal ganglia germinoma at a tertiary centre in Hong Kong. Their clinical presentation, initial serum beta human chorionic gonadotropin (bHCG) and alpha fetoprotein (AFP) levels, radiological features, and treatment response were reviewed.

**Results:** All five patients were male (mean [ $\pm$  standard deviation] age, 15.6  $\pm$  6.8 years). The most common presentation was contralateral weakness (n=3). 80% of the patients (n=4) had elevated serum bHCG level (normal range: <5.0 IU/L) while all had normal serum AFP level (normal range: <6.0 ng/mL). Computed tomography (CT) brain studies detected hyperdense component in all basal ganglia germinoma. Magnetic resonance imaging (MRI) brain studies demonstrated complex mixed cystic and solid appearance (mean [ $\pm$  standard deviation] diameter, 2.7  $\pm$  0.6 cm) with variable degree of contrast enhancement. Cerebrospinal fluid dissemination was seen in one patient complicated by hydrocephalus. More than half of the patients (n=3) showed smaller ipsilateral cerebral peduncle at the time of presentation. Radiotherapy was given to all patients while three received adjuvant chemotherapy. Most (n=4) showed complete response without MRI evidence of residual tumour. One patient had excellent recovery without any focal neurological deficit; three experienced mild residual hemiplegia.

**Conclusion:** Atypical location of germinoma in basal ganglia commonly presents with contralateral weakness and elevated serum bHCG level. Characteristic imaging features include hyperdense component on CT and complex mixed cystic and solid appearance, contrast enhancement and ipsilateral Wallerian degeneration on MRI. Early recognition of the disease is essential for accurate diagnosis and prompt management to improve the neurological outcomes of these patients.

Key Words: Basal ganglia; Germinoma

**Correspondence:** Dr JCX Chan, Department of Radiology, Tuen Mun Hospital, Tuen Mun, Hong Kong. Email: jasonchancx@gmail.com

Submitted: 28 Sep 2017; Accepted: 21 Nov 2017.

Disclosure of Conflicts of Interest: All authors have disclosed no conflicts of interest.

Funding/Support: This research received no specific grant from any funding agency in the public, commercial, or not-for-profit sectors.

Ethics Approval: This study was approved by the New Territories West Cluster Clinical and Research Ethics Committee. The need for informed consent was waived by the Committee.

# 中文摘要

# 基底核生殖細胞瘤臨床表現、影像學表徵及治療反應的病例研究 陳積聖、楊子慧、劉顯宇、陳崇文、王耀忠、蕭志偉

目的:回顧性評論五位基底核生殖細胞瘤患者的臨床表現、影像學表徵及治療效果。 方法:由2007年到2015年期間,回顧香港一所專科醫療中心五位組織學確診基底核生殖細胞瘤病人 的臨床表現,始初血清內乙型絨毛膜促性腺激素及甲胎蛋白的水平,影像學表徵及治療效果。 結果:五位病人全為男性(平均年齡 ± 標準差:15.6 ± 6.8歲)。最常見的表徵為對側肢體無力 (n=3)。八成病人(n=4)的血清內乙型絨毛膜促性腺激素的水平過高(正常值低於5.0 IU/L), 而甲胎蛋白的水平則為正常(正常值低於6.0 ng/mL)。電腦斷層掃描(CT)顯示所有基底核生殖 細胞瘤均有高密度部分。磁力共振成像(MRI)顯示複雜性囊性及腫塊(平均長度 ± 標準差:2.7 ±0.6 cm),並有不同程度的造影訊號增強。一位病人發現腦脊液擴散導致腦積水。超過一半患者 (n=3)於病發時的同側大腦腳細小。所有病人均接受放射治療,三位病人接受輔助化療。大部分 病人(n=4)的治療效果為完全有效並且在MRI上沒有剩餘腫瘤。一位病人康復良好並沒有任何局部 神經功能缺損;三位病人則有輕微偏癱。

結論:生殖細胞瘤原發於基底核為非典型的位置,通常表徵包括對側肢體無力,以及血清內乙型絨 毛膜促性腺激素水平升高。影像學特性在CT上為高密度部分,在MRI上為複雜性囊性及腫塊,造影 訊號增強及同側Wallerian退變。早期發現病情可準確診斷及迅速處理病情,從而改善這些病人的神 經學治療結果。

## **INTRODUCTION**

Primary intracranial germ cell tumours are rare, accounting for up to 0.5% to 2.1% of primary brain tumours in children and adolescents. Among the different types of germ cell tumours, germinoma is the most common histological type.<sup>1,2</sup> Most germinomas arise in the midline from the pineal and suprasellar regions, but about 5% to 10% of intracranial germinomas arise from the off-midline cerebral parenchyma including the basal ganglia or the thalamus.<sup>3</sup> Early diagnosis of basal ganglia germinoma (BGG) is usually difficult, owing to its rarity and atypical clinical signs of this pathology, and because the magnetic resonance imaging (MRI) features at early stage may also be non-specific.<sup>4</sup> This case series aims to describe the clinical presentation, radiological features, and treatment response of BGG upon retrospective review of five patients.

### METHODS

Patients diagnosed and histologically confirmed to have BGG from 2007 to 2015 at Tuen Mun Hospital, Hong Kong, were retrospectively reviewed. Five patients were included: all were male patients, mean age at diagnosis 15.6 years, range 7 to 23 years. Clinical presentation, initial serum tumour marker levels (beta human chorionic gonadotropin [bHCG], normal range <5.0 IU/L and alpha fetoprotein [AFP], normal range <6.0 ng/mL), radiological features (computed tomography [CT] and MRI), and treatment response of all patients were reviewed.

## Cases

#### Case 1

In January 2009, a 19-year-old male patient attended the Accident and Emergency Department of our hospital, complaining of increased clumsiness of the left side of the body for 1 month prior to admission. Neurological examination upon admission demonstrated mild left hemiparesis and hyperreflexia. Plain CT of the brain (January 2009) revealed a mixed hypodense and hyperdense lesion in the right basal ganglia (Figure 1a). Contrast MRI of the brain confirmed a 3-cm complex mixed cystic and solid mass in the right lentiform nucleus and globus pallidus (Figure 1b and c) with partial

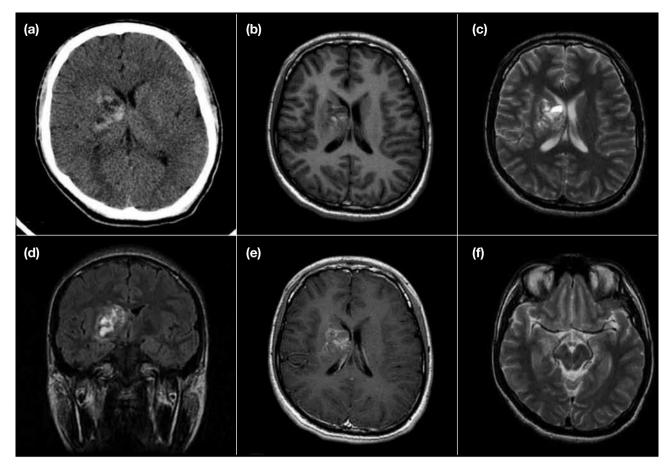

**Figure 1.** Case 1. 19-year-old male patient. (a) Computed tomography of the brain showed mixed hypodense and hyperdense lesion in right basal ganglia with mild mass effect onto ipsilateral frontal horn. (b) Axial T1-weighted; (c) T2-weighted; and (d) fluid-attenuated inversion recovery magnetic resonance (MR) images confirmed the presence of the lesion with mixed cystic and solid components, together with fluid-fluid levels within the cystic component. (e) Post-contrast T1-weighted MR image revealed patchy enhancement over the periphery of the solid component. (f) Axial T2-weighted MR image at the midbrain level showed a smaller right cerebral peduncle.

extension to right thalamus (Figure 1d). Fluid-fluid levels were observed within the cystic component. There was patchy enhancement over the periphery of the solid component (Figure 1e). The ipsilateral cerebral peduncle was smaller (Figure 1f). The patient was suspected to have BGG and this was later confirmed by biopsy. There was no evidence of cerebrospinal fluid (CSF) seeding in the subsequent spinal MRI. Serum bHCG level was elevated to 191.6 IU/L. He was treated with chemotherapy followed by craniospinal irradiation. The most recent MRI (October 2016) showed residual cystic changes with haemosiderin deposition in the right basal ganglia and no evidence of tumour recurrence. His left hemiparesis improved slightly but there was persistent spasticity in the left upper limb requiring Botox injection.

#### Case 2

In June 2015, a 19-year-old male patient was admitted

to our hospital because of repeated early morning vomiting for 3 months prior to admission. Neurological examination was unremarkable. Plain CT of the brain (June 2015) showed a hyperdense focus in the right globus pallidus (Figure 2a). The patient's symptoms improved partially after symptomatic treatment. Initial private contrast MRI (April 2016) demonstrated T2weighted hyperintense signal in the bilateral frontal white matter and the right lentiform nucleus with restricted diffusion and contrast enhancement. The patient was suspected to have dysmyelinating or demyelinating disease. However, subsequent contrast MRI (May 2016) at our centre showed interval enlargement of the lesion in the right lentiform (2.6 cm) with a mixed cystic and solid appearance (Figure 2c and d). Stereotactic biopsy revealed histology of germinoma. The patient then developed diabetes insipidus and cortisol insufficiency. Subsequent MRI (June 2016) revealed subependymal

#### Basal Ganglia Germinoma

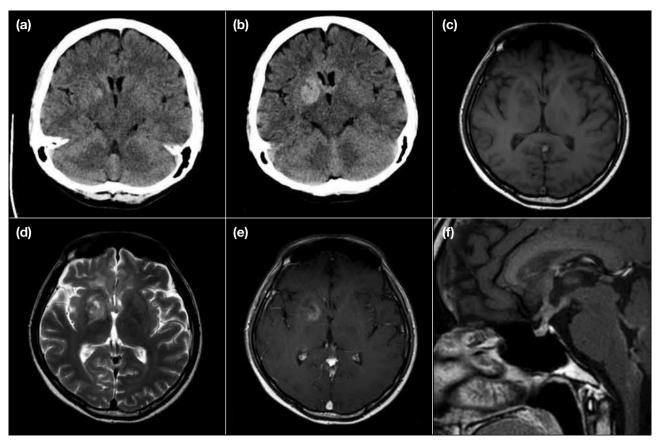

**Figure 2.** Case 2. 19-year-old male patient. (a) Initial computed tomography (CT) of the brain (June 2015) showed focal hyperdense lesion in the right globus pellidus. (b) Follow-up CT of the brain (May 2016) showed an interval enlargement of the hyperdense lesion occupying the right lentiform nucleus. Repeated magnetic resonance imaging (MRI; May 2016) (c) axial T1-weighted, (d) T2-weighted, and (e) post-contrast T1-weighted images demonstrated the mixed cystic and solid appearance of the right lentiform nucleus lesion. (f) The patient then developed diabetes insipidus and cortical insufficiency; subsequent MRI (June 2016) sagittal post-contrast T1-weighted image of the pituitary gland demonstrated abnormal thickening of the pituitary stalk with contrast enhancement extending to hypothalamus.

spread to the fourth ventricle and abnormal thickening of pituitary stalk extending to hypothalamus (Figure 2f). Serum tumour markers were all normal. The patient was treated with craniospinal irradiation. The most recent MRI (April 2017) showed complete resolution of tumour with small residual cystic changes in the right globus pallidus and minimal right Wallerian degeneration (Figure 3). The patient experienced persistent diabetes insipidus and cortisol insufficiency and was placed on hormonal replacement, but there was no clinical evidence of contralateral weakness.

### Case 3

In February 2008, a 7-year-old male patient complained of progressive left lower limb weakness and clumsiness for 1 month prior to admission, as well as acute-onset left upper limb weakness. Neurological examination revealed left-sided hemiparesis with hyperreflexia. Plain CT of the brain (February 2008) showed homogenous hyperdense lesion in the right lentiform nucleus with suspicious extension to the right cerebral peduncle. First contrast MRI (February 2008) found a 2-cm solid mass with cystic components in the right globus pallidus (Figure 4a and b), also involving right cerebral peduncle. There was patchy enhancement of the solid part. Follow-up contrast MRI (June 2008) showed an interval enlargement of the lesion (Figure 4c and d) with involvement of right cerebral peduncle (Figure 4e and f) and high choline peak on MR spectroscopy (Figure 4g) but no evidence of CSF seeding. Biopsy confirmed the diagnosis. Serum bHCG was elevated to 6.2 IU/L. The patient completed chemotherapy and radiotherapy in 2009 with good imaging response. The most recent MRI (October 2016) showed static residual cystic changes and haemosiderin deposition. The patient's spastic left hemiparesis remained stable.

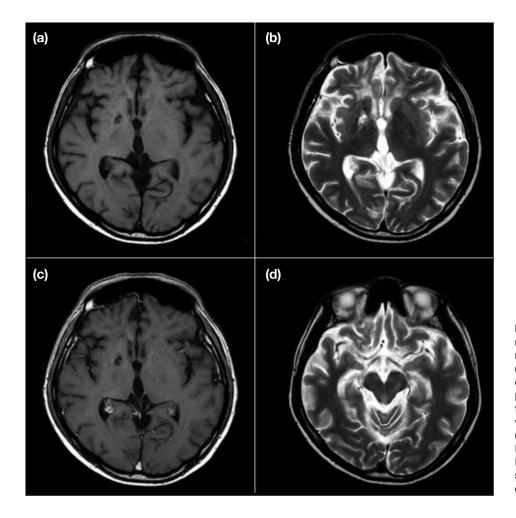

Figure 3. Case 2. 19-year-old male patient. Post-treatment magnetic resonance imaging (MRI) demonstrated cvstic changes in the right globus pallidus without evidence of tumour recurrence. (a) Axial T1weighted; (b) T2-weighted; and (c) post-contrast T1-weighted MR images. (d) Axial T2-weighted MR image at the midbrain level showed minimal right Wallerian degeneration.

#### Case 4

In September 2014, a 23-year-old male patient was admitted for recurrent syncope. Plain CT of the brain (September 2014) showed a multiloculated cystic lesion in the left basal ganglia with hyperdense solid components and involvement of the left lateral, third, and fourth ventricles and the periaqueductal region, leading to obstructive hydrocephalus. Contrast MRI (September 2014) confirmed the presence of a 3.2-cm mixed cystic and solid lesion in the left basal ganglia, with multiple heterogenous masses along the walls of frontal horns and the third and fourth ventricles suspicious of CSF metastases, complicated by obstructive hydrocephalus (Figure 5). Serum bHCG level was elevated to 10.3 IU/L. Contrast MRI of the spine (September 2014) excluded drop metastasis. The patient had urgent third ventriculostomy for decompression and tumour biopsy to confirm diagnosis of germinoma. He received local radiotherapy followed by craniospinal irradiation. His latest contrast MRI study (February 2015) showed a significant reduction in size of the left basal ganglia mass, with residual cystic components and mild contrast enhancement of the septae. There was also regression of the previously detected multiple periventricular heterogeneous masses. In November 2015, the patient was found collapsed at home and was asystolic upon arrival at the Accident and Emergency Department of our hospital. The exact cause of death cannot be determined from reviewing the electronic patient records.

#### Case 5

In July 2007, a 10-year-old male patient complained of right-hand clumsiness and right-sided weakness for 2 months prior to admission. Plain CT of the brain (July 2007) revealed a heterogeneous hyperdense lesion in the left basal ganglia without perilesional oedema. Subsequent contrast MRI (July 2007) showed a 3.5-cm lobulated T1-weighted isointense T2weighted hyperintense lesion with cystic components predominantly in the left caudate nucleus with

#### Basal Ganglia Germinoma

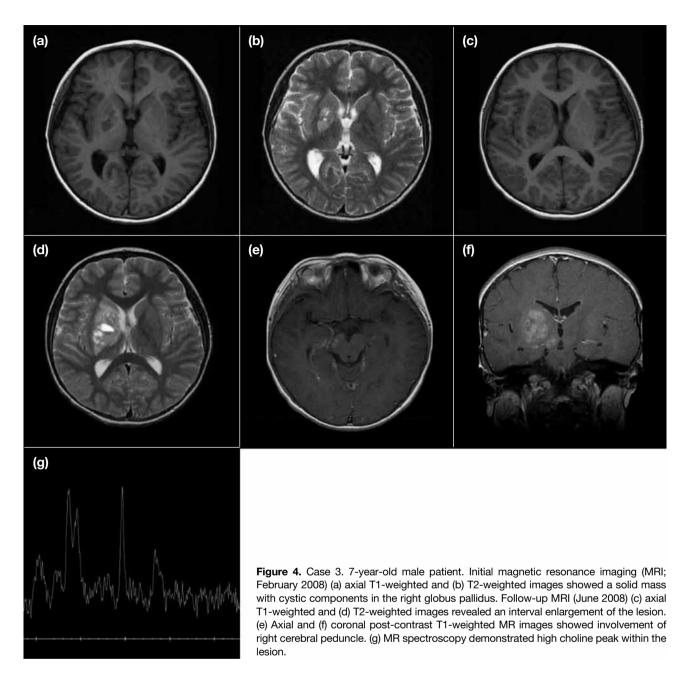

involvement of the left internal capsule, lentiform nucleus, and anterior corona radiata. Contrast enhancement of the solid component was observed. The left cerebral peduncle was also smaller (Figure 6a). Serum AFP and bHCG were not elevated. Open brain biopsy confirmed the diagnosis of BGG. Postoperative contrast MRI of the brain and whole spine (July 2007) excluded CSF metastasis. After four cycles of reduceddose chemotherapy, follow-up contrast MRI (October 2007) showed a residual enhancing nodule within one of the cystic components of the left basal ganglia lesion. Excisional biopsy was performed which excluded residual tumour. The patient completed reduced-dose craniospinal radiotherapy in November 2007. The most recent MRI (May 2017) showed no evidence of recurrence but showed persistent left-sided Wallerian degeneration (Figure 6b). The patient recovered well with mild residual right hemiparesis.

## DISCUSSION

Intracranial germ cell tumours are rare primary malignant brain tumours that primarily affect children and adolescents, with a peak incidence in the second decade of life.<sup>5</sup> These tumours typically affect the

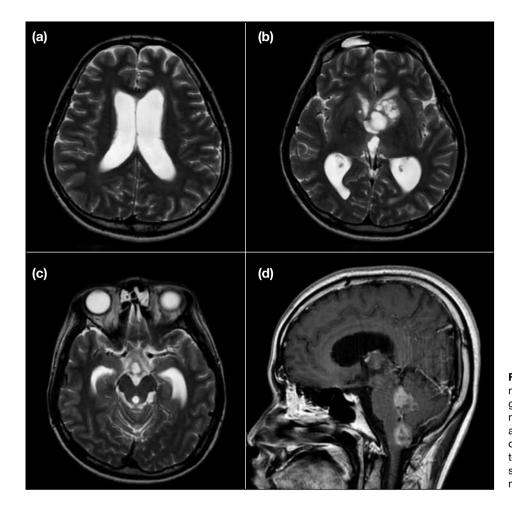

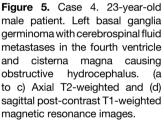

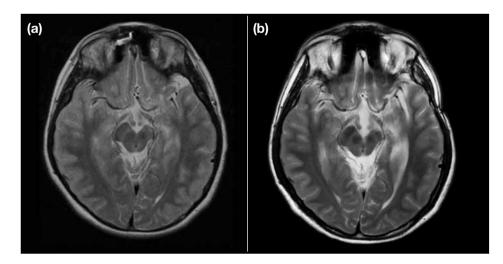

Figure 6. Case 5. 10-year-old male patient presenting with right hemiparesis. (a) First magnetic resonance imaging (July 2007) axial T2-weighted image showed evidence of left Wallerian degeneration. (b) Post-treatment follow-up magnetic resonance imaging (May 2017) axial T2-weighted image showed similar degree of persistent left-sided Wallerian degeneration.

midline structures including suprasellar and pineal regions. However, they can develop away from midline structures in the basal ganglia, the thalamus, and occasionally the telencephalon. Thus, BGG is a distinct type of intracranial germ cell tumour, in terms

of presentation and imaging findings. There is a higher prevalence of BGG in Japan and East Asia, and a striking male predominance.<sup>6,7</sup> All patients in our small case series were young and male, reflecting the previously reported demographic distribution. Owing to the location of BGG, the patients usually present with hemiparesis and extrapyramidal signs, such as dystonia, rigidity, bradykinesia, or dyskinesia.<sup>1</sup> In the present study, three of the patients presented with hemiparesis of varying severity and clumsiness (Table 1) with initial MRI studies demonstrating a small ipsilateral cerebral peduncle. Even with proper

Table 1. Clinical data of patients with basal ganglia germinoma (n=5).\*

	Clinical data
Age, mean± SD (range), years	15.6 ± 6.8 (7-23)
Male sex	5 (100%)
Lesion size, mean ± SD (range), cm	2.7 ± 0.6 (2-3.5)
Clinical presentation	
Contralateral weakness	3 (60%)
Repeated vomiting	1 (20%)
Recurrent loss of consciousness	1 (20%)
Elevated serum bHCG level (normal range:	4 (80%)
<5.0 IU/L)	
Elevated serum AFP level (normal range:	0
<6.0 ng/mL)	

Abbreviations: AFP = alpha fetoprotein; bHCG = beta human chorionic gonadotropin; SD = standard deviation.

\* Data are presented as No. (%) of patients unless otherwise indicated.

treatment, the hemiparesis regressed only partially or not at all, probably due to the infiltrative growth pattern of germinomas.<sup>4</sup>

Diabetes insipidus is often the first and only symptom associated with suprasellar germinoma. In some cases, it develops before MRI visualisation of the tumour.<sup>8,9</sup> In our case series, diabetes insipidus was found in one case which showed subependymal spread of the disease affecting the pituitary stalk and its functions, indicating a high tendency of the tumour to invade the adjacent brain parenchyma and seed in the subarachnoid spaces.<sup>10</sup>

The literature describes patients with BGG presenting with pathological vomiting without hydrocephalus.<sup>9</sup> These symptoms are difficult to explain; they may be related to hidden dissemination of the tumour to the medulla oblongata.

Diagnosis of BGG at an early stage can be difficult, owing to the insidious onset of non-specific neurological deficits.<sup>11</sup> Imaging is usually the first clue to diagnosis. However, to derive an early diagnosis, it is mandatory to recognise the subtle findings of BGG. Early CT features can be quite variable, but most reports describe

Case	СТ	MRI				
	Hyperdense component	T1W	T2W	Appearance	T1W+C	Ipsilateral Wallerian degeneration
1	+	Hypo/iso	Hyper	Mixed cystic and solid	+	+
2	+	Нуро	Hyper	Mixed cystic and solid	+	-
3	+	Нуро	Hyper	Mixed cystic and solid	+	+
4	+	Нуро	Hyper	Mixed cystic and solid	+	-
5	+	lso	Hyper	Mixed cystic and solid	+	+

Table 2. Imaging characteristics of basal ganglia germinoma in CT and MRI.

Abbreviations: - = study performed with negative results; + = study performed with positive results; CT = computed tomography; Hyper = hyperintense; Hypo = hypointense; Iso = isointense; MRI = magnetic resonance imaging; T1W = T1-weighted; T2W = T2-weighted; T1W+C = T1-weighted with gadolinium contrast.

 Table 3. Treatment and clinical outcomes of patients with basal ganglia germinoma.

Case	Rx	CTx	Tx response based on MRI	Morbidity	Mortality
1	Yes	Yes	CR	Left-sided weakness, spasticity requiring botox injection	No
2	Yes	No	CR	No focal neurological deficit. Diabetes insipidus and cortisol insufficiency	No
3	Yes	Yes	CR	Left-sided weakness, spasticity requiring botox injection	No
4	Yes	No	PR	Unsteady gait, mental slowness	Yes
5	Yes	Yes	CR	Mild right-sided weakness	No

Abbreviations: CR = complete response; CTx = chemotherapy; MRI = magnetic resonance imaging; PR = partial response; Rx = radiotherapy; Tx = treatment.

the presence of a homogeneous or inhomogeneous hyperdense component in an irregularly defined lesion.<sup>10,12,13</sup>

Early MRI signs may show small areas of signal changes in the basal ganglia without contrast enhancement, leading to misinterpretation as non-neoplastic lesions (stroke, demyelination).<sup>10,13,14</sup> In the more advanced stages of the disease, the tumour can present as an irregular solid area with cystic components and variable contrast enhancement.<sup>3,7,15,16</sup> Despite the size of the tumour, surrounding oedema is usually minimal, indicating its infiltrative nature. Intratumoural haemorrhage is not uncommonly found on MRI, explaining its heterogeneous MRI signals. Ipsilateral Wallerian degeneration is also a feature of germinomas of the basal ganglia (Table 2).<sup>17-20</sup> Our observations in the present cases confirm these data. There are reported cases of multifocal germinoma involving the basal ganglia and other parts of the brain,<sup>21</sup> which was also seen in one of the present cases.

The main radiological differentials for BGG include glioma and lymphoma. It is sometimes difficult to differentiate these entities on imaging findings alone. Assays of serum and CSF tumour markers can be helpful to derive the correct diagnosis.

Germinomas usually show a remarkable response to chemotherapy and radiotherapy, leading a good prognosis and high chance of survival for these patients.<sup>4,11,22,23</sup> In our case series, all patients had complete or near-complete response of the tumour, with a survival rate of 80%. One patient even had complete neurological recovery (Table 3). However, if the diagnosis is delayed, the disease can become disseminated by local or CSF spread, similar to germinomas elsewhere in the suprasellar or pineal region.

### Limitation

Our study is limited by a small sample size owing to the rarity of the disease and retrospective nature of data collection. Future multi-centred study may allow subgroup analysis to provide better information of disease prognosis for treating physicians and patients.

# CONCLUSIONS

BGG is a very rare pathology. The atypical location of this type of germinoma usually presents with hemiparesis and extrapyramidal signs, and elevated serum bHCG level. Initial CT and MRI findings can be subtle. Typical imaging findings include hyperdense component within the lesion on CT, and complex mixed cystic and solid appearance with enhancement on MRI. Evidence of Wallerian degeneration in early imaging often indicates the presence of hemiparesis and perhaps predicts its irreversibility. With recognition of this rare disease entity, early diagnosis can be achieved by clinical and radiological correlation, and imaging-based biopsy. Prompt treatment can thus be given to help improve neurological outcomes of these patients.

#### REFERENCES

- Konovalov AN, Kadyrov SU, Tarasova EM, Mazerkina NA, Gorelyshev SK, Khukhlaeva EA, et al. Basal ganglia germinomas in children. Four clinical cases and a literature review. Zh Vopr Neirokhir Im N N Burdenko. 2016;80:71-82. Crossref
- Matsutani M, Sano K, Takakura K, Fujimaki T, Nakamura O, Funata N, et al. Primary intracranial germ cell tumors: a clinical analysis of 153 histologically verified cases. J Neurosurg. 1997;86:446-55. Crossref
- Auyeung KM, Khong PL, Mak HK, Chan GC. Unilateral germinoma in the basal ganglia: computed tomography and magnetic resonance imaging findings. J Hong Kong Coll Radiol. 2008;11:24-7.
- Tso WW, Yung AW, Lau HY, Chan GC. Basal ganglia germinoma: MRI classification correlates well with neurological and cognitive outcome. J Pediatr Hematol Oncol. 2014;36:e443-7. Crossref
- Villani A, Bouffet E, Blaser S, Millar BA, Hawkins C, Bartels U. Inherent diagnostic and treatment challenges in germinoma of the basal ganglia: a case report and review of the literature. J Neurooncol. 2008;88:309-14. Crossref
- Wang Y, Zou L, Gao B, Intracranial germinoma: clinical and MRI findings in 56 patients. Childs Nerv Syst. 2010;26:1773-7. Crossref
- Tamaki N, Lin T, Shirataki K, Kohkichi H, Kurata H, Matsumoto S, et al. Germ cell tumors of the thalamus and the basal ganglia. Childs Nerv Syst. 1990;6:3-7. Crossref
- Utsuki S, Oka H, Tanizaki Y, Kondo K, Fujii K. Radiological features of germinoma arising from atypical locations. Neurol Med Chir (Tokyo). 2005;45:268-71. Crossref
- Wang KC, Kim SK, Park SH, Kim IO, Phi JH, Cho BK. Intracranial germ cell tumors. In: Tonn JC, Westphal M, Rutka JT, editors. Oncology of CNS Tumors. Springer-Verlag Berlin Heidelberg, 2010. p 571-85. Crossref
- Okamoto K, Ito J, Ishikawa K, Morii K, Yamada M, Takahashi N, et al. Atrophy of the basal ganglia as the initial diagnostic sign of germinoma in the basal ganglia. Neuroradiology. 2002;44:389-94. Crossref
- Rasalkar D, Chu WC, Cheng FW, Paunipagar BK, Shing MK, Li CK. Atypical location of germinoma in basal ganglia in adolescents: radiological features and treatment outcomes. Br J Radiol. 2010;83:261-7. Crossref
- Soejima T, Takeshita I, Yamamoto H, Tsukamoto Y, Fukui M, Matsuoka S. Computed tomography of germinomas in basal ganglia and thalamus. Neuroradiology. 1987;29:366-70. Crossref
- Higano S, Takahashi S, Ishii K, Matsumoto K, Ikeda H, Sakamoto K. Germinoma originating in the basal ganglia and thalamus: MR and CT evaluation. AJNR Am J Neuroradiol. 1994;15:1435-41.
- Kim D, Yoon PH, Ryu YH, Jeon P, Hwang GJ. MRI of germinomas arising from the basal ganglia and thalamus. Neuroradiology. 1998;40:507-11. Crossref
- 15. Komatsu Y, Narushima K, Kobayashi E, Ebihara R, Enomoto

T, Nose T, et al. CT and MR of germinoma in the basal ganglia. AJNR Am J Neuroradiol. 1989;10(5 Suppl):S9-S11.

- Moon WK, Chang KH, Kim IO, Han MH, Choi CG, Suh DC, et al. Germinomas of the basal ganglia and thalamus: MR findings and a comparison between MR and CT. AJR Am J Roentgenol. 1994;162:1413-7. Crossref
- Kim CH, Paek SH, Park IA, Chi JG, Kim DG. Cerebral germinoma with hemiatrophy of the brain: report of three cases. Acta Neurochir (Wien). 2002;144:145-50. Crossref
- Liu E, Robertson RL, du Plessis A, Pomeroy SL. Basal ganglia germinoma with progressive cerebral hemiatrophy. Pediatr Neurol. 1999;20:312-4. Crossref
- Nagata K, Nikaido Y, Yuasa T, Fujimoto K, Kim YJ, Inoue M. Germinoma causing Wallerian degeneration. Case report and review of the literature. J Neurosurg. 1998;88:126-8. Crossref

- Ozelame RV, Shroff M, Wood B, Bouffet E, Bartels U, Drake JM, et al. Basal ganglia germinoma in children with associated ipsilateral cerebral and brain stem hemiatrophy. Pediatric Radiol. 2006;36:325-30. Crossref
- Tang J, Ma Z, Luo S, Zhang Y, Jia G, Zhang J. The germinomas arising from the basal ganglia and thalamus. Childs Nerv Syst. 2008;24:303-6. Crossref
- 22. Sonoda Y, Kumabe T, Sugiyama S, Kanamori M, Yamashita Y, Saito R, et al. Germ cell tumors in the basal ganglia: problems of early diagnosis and treatment. J Neurosurg Pediatr. 2008;2:118-24. Crossref
- 23. Kawabata Y, Takahashi JA, Arakawa Y, Shirahata M, Hashimoto N. Long term outcomes in patients with intracranial germinomas: a single institution experience of irradiation with or without chemotherapy. J Neurooncol. 2008;88:161-7. Crossref