

### **Supplementary material**

The supplementary material was provided by the authors and some information may not have been peer reviewed. Accepted supplementary material will be published as submitted by the authors, without any editing or formatting. Any opinions or recommendations discussed are solely those of the author(s) and are not endorsed by the Hong Kong College of Radiologists. The Hong Kong College of Radiologists disclaims all liability and responsibility arising from any reliance placed on the content.

Supplement to: ES Lo, SC Woo, SKH Wong, LF Cheng, KM Chan, WK Ng. Salvaging inadvertent subintimal stenting with double-barrel subintimal stenting: a case report.

Hong Kong J Radiol 2026 Mar;29(1):Epub 10 Mar 2026.

<https://doi.org/10.10829/hkjr2518009>.

**Supplementary Figure.** Major interventions and progress.



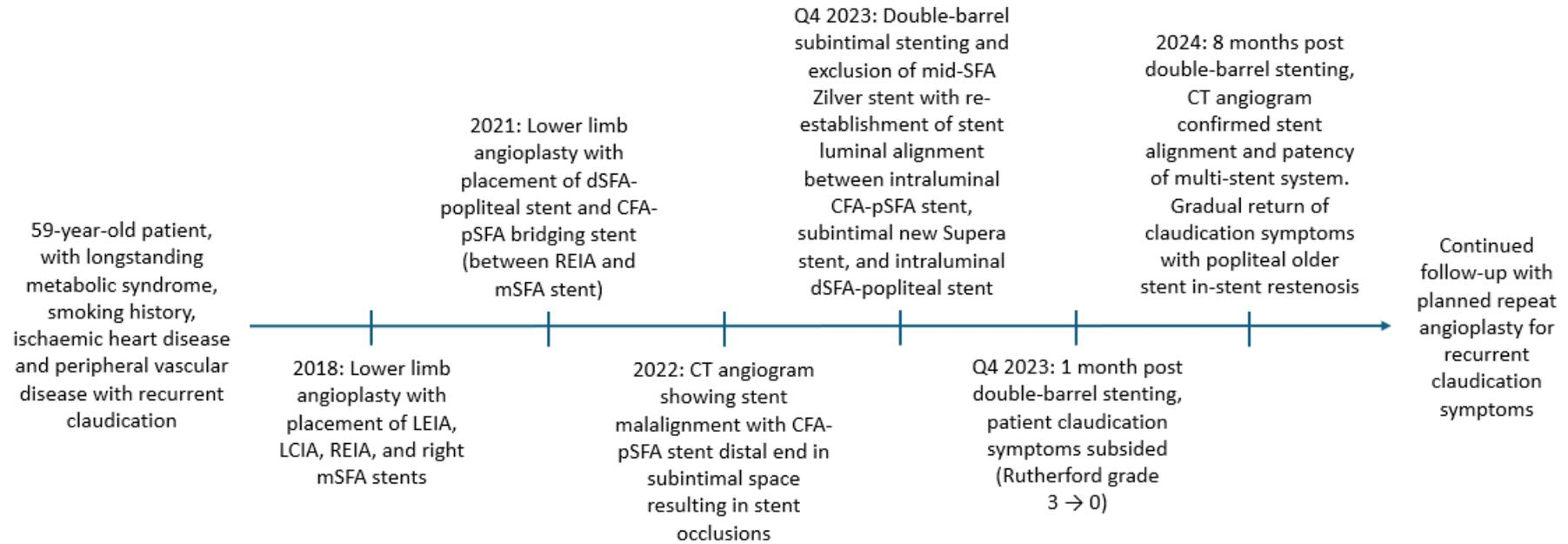

**Abbreviations:** CFA-pSFA = common femoral artery to the proximal superficial femoral artery; CT = computed tomography; dSFA = distal superficial femoral artery; LCIA = left common iliac artery; LEIA = left external iliac artery; mSFA = mid superficial femoral artery; REIA = right external iliac artery