
ORIGINAL ARTICLE

Can Machine Learning of Magnetic Resonance Imaging Textural Features Differentiate Intra- and Extra-Axial Brain Tumours? A Feasibility Study

Ohoud Alaslani¹, Nima Omid-Fard¹, Rebecca Thornhill¹, Nick James², Rafael Glikstein¹

¹Department of Radiology, University of Ottawa, Ottawa, Canada

²Systems Integration and Architecture, The Ottawa Hospital, Ottawa, Canada

ABSTRACT

Introduction: Determining the origin of intracranial lesions can be challenging. This study aimed to assess the feasibility of a machine learning model in distinguishing intra-axial (IA) from extra-axial (EA) brain tumours using magnetic resonance imaging (MRI).

Methods: We retrospectively reviewed 92 consecutive adult patients (age >18 years) with newly diagnosed solitary brain lesions who underwent contrast-enhanced brain MRI at our institution from January 2017 to December 2018. Tumour volumes of interest (VOIs) were manually segmented on both T2-weighted and T1-weighted post-contrast images. An XGBoost machine learning algorithm was used to generate classification models based on textural features extracted from the segmented VOIs, with histopathology as the reference standard.

Results: Among the 92 lesions analysed, 70 were IA and 22 were EA. The area under the receiver operating characteristic curve for identifying IA tumours was 0.91 (95% confidence interval [95% CI] = 0.89-0.93) for the T1-weighted post-contrast model, 0.81 (95% CI = 0.78-0.84) based on T2-weighted imaging model, and 0.92 (95% CI = 0.90-0.94) for the combined model. All models demonstrated high sensitivity (>90%) for identifying intra-axial tumours, though specificity was lower (39%-64%). Despite this, models achieved acceptable levels of accuracy (>80%) and precision (>88%).

Conclusion: This preliminary study demonstrates the feasibility of a machine learning classification model for differentiating IA from EA tumours using MRI textural features. While sensitivity was high, specificity was limited, likely due to the class imbalance. Further studies with balanced datasets and external validation are warranted.

Key Words: Machine learning; Magnetic resonance imaging; Neoplasms

Correspondence: Dr R Glikstein, Department of Radiology, University of Ottawa, Ottawa, Canada
Email: rglikstein@toh.ca

Submitted: 4 January 2024; Accepted: 3 September 2024.

Contributors: OA, RT, NJ and RG designed the study. OA, RT and NJ acquired the data. All authors analysed the data. OA, NO, RT and NJ drafted the manuscript. All authors critically revised the manuscript for important intellectual content. All authors had full access to the data, contributed to the study, approved the final version for publication, and take responsibility for its accuracy and integrity.

Conflicts of Interest: All authors have disclosed no conflicts of interest.

Funding/Support: This research received no specific grant from any funding agency in the public, commercial, or not-for-profit sectors.

Data Availability: All data generated or analysed during the present study are available from the corresponding author on reasonable request.

Ethics Approval: This research was approved by Ottawa Health Science Network Research Ethics Board, Canada (Ref No.: #2020033-01H). A waiver of patient consent was granted by the Board due to the retrospective nature of the research.

中文摘要

磁力共振影像紋理特徵的機器學習能否區分腦內與腦外腫瘤？一項可行性研究

Ohoud Alaslani, Nima Omid-Fard, Rebecca Thornhill, Nick James, Rafael Glikstein

引言：確定顱內病變的來源可具挑戰性。本研究旨在評估機器學習模型在磁力共振影像中區分腦內與腦外腫瘤的可行性。

方法：本研究回顧分析2017年1月至2018年12月期間於本院接受增強磁力共振影像檢查的92位連續成年患者（年齡18歲以上），這些患者均為新診斷的單發性腦病變個案。研究人員於T2加權影像及T1加權增強影像上手動分割腫瘤感興趣體積，並從中提取紋理特徵。之後，應用XGBoost機器學習演算法，並以組織病理學結果為參考標準，建立分類模型。

結果：92個病灶中，70個為腦內腫瘤，22個為腦外腫瘤。T1加權增強影像模型辨識腦內腫瘤的受試者工作特徵曲線下面積為0.91（95%置信區間 = 0.89-0.93），T2加權影像模型為0.81（95%置信區間 = 0.78-0.84），組合模型則為0.92（95%置信區間 = 0.90-0.94）。所有模型對識別腦內腫瘤均表現出較高敏感度（>90%），但特異性相對較低（39%-64%）。儘管如此，模型仍達到可接受的準確度（>80%）與精確度（>88%）。

結論：本初步研究證實，應用磁力共振影像紋理特徵建立機器學習分類模型，有助於區分腦內與腦外腫瘤。雖然模型具備良好敏感度，但特異性較低，可能與類別不平衡有關。建議未來研究採用類別平衡的資料集，並進行外部驗證，以提升模型效能與泛化能力。

INTRODUCTION

Intracranial tumours can pose a diagnostic challenge in clinical practice. Recent advancements in artificial intelligence in radiology may provide additional diagnostic information. Radiomics techniques such as texture analysis can reveal grey-level patterns beyond what is possible through expert human visual perception alone.¹ Numerous quantitative textural features can be derived, including simple statistics based on grey-level histograms, and higher-order features based on spatial relationships among pixels.² These radiomic features, derived from conventional magnetic resonance imaging (MRI) sequences, can be leveraged to train various machine learning (ML) models to detect and classify brain tumours, as well as predict prognosis and treatment response.³⁻⁵

Previous applications of radiomics in brain tumour research have aimed to improve diagnosis and post-treatment imaging of gliomas, including grading, distinguishing tumour progression from pseudoprogression, patient survival, and genetic

expression.^{3,4} Other neuro-oncologic ML advances include differentiating gliomas from mimics such as meningiomas, pituitary tumours, and solitary metastases,^{5,6} diagnosis of paediatric tumours,^{7,8} and detecting metastases.⁹ Radiomic approaches can offer more consistent results with good external validity, compared to the interrater variability of human readers.⁶ More recently, deep learning models trained to detect brain metastases have shown advantages over classical ML in terms of lower false-positive rates albeit with greater training data requirements.⁹

Accurately determining whether a lesion arises from within the brain parenchyma (intra-axial, IA) or from the surrounding structures (extra-axial, EA) is crucial for diagnosis and treatment planning. This study aimed to determine whether ML of MRI radiomic features can differentiate between IA and EA locations.

METHODS

Patient Population

This retrospective study performed at a single tertiary-

care academic centre. Medical record review was conducted per the guidelines of the Institutional Review Board. We identified 92 consecutive adult patients (age >18 years) who underwent brain MRI for a newly diagnosed solitary brain lesion from January 2017 to December 2018. Patients with multiple lesions or prior surgery or chemo/radiotherapy were excluded. Data on age, sex, and final histopathology were recorded.

Magnetic Resonance Imaging

MRI of the brain was performed using 1.5 T (25 IA and 9 EA tumours; Siemens Magnetom Symphony, Siemens Medical Systems, Erlangen, Germany) or 3 T (45 IA and 13 EA tumours; Siemens Tim Trio or GE DISCOVERY MR 750w, GE Medical Systems, Milwaukee [WI], US) systems. Using a dedicated head coil, three-dimensional (3D) axial stacks of post-contrast T1-weighted imaging (T1WI) and T2-weighted imaging (T2WI) were acquired with the following parameters: 1.5 T: T2WI (fast spin echo with fat saturation): TR/TE 3510/97, echo train length 9, flip angle 180°, section thickness 5.5 mm; post-contrast T1WI (fast spoiled gradient echo with fat saturation): TR/TE 6.73/2.71, flip angle 15°, section thickness 1 mm. 3 T: T2WI (fast spin echo with fat saturation): TR/TE 6700/97, echo train length 18, flip angle 120°, section thickness 3 mm; post-contrast T1WI (fast spoiled gradient echo): TR/TE 8.48/3.21, flip angle 12°, section thickness 1 mm. Post-contrast T1WI were acquired after hand injection of 0.1 mmol/kg of gadobutrol (Gadovist; Bayer Healthcare, Hong Kong, China), followed by a 10–20 mL saline flush, using a 4–5-minute delay before acquisition at 3 T and a 6-to-7-minute delay at 1.5 T. All images were reviewed using a Picture Archiving Computed System (PACS;

Horizon Medical Imaging, McKesson Corporation, San Francisco [CA], US).

Histopathology

The IA or EA designation was confirmed by final histopathology following biopsy, extracted from the electronic medical records. The specimens were obtained by the neurosurgeons and analysed by the neuropathologists at our centre.

Image Analysis and Tumour Segmentation

Tumour volumes of interest (VOI) were manually segmented on both T2WI and post-contrast T1WI using ImageJ version 1.52r (National Institutes of Health, US, <https://imagej.net/>) by a neuroradiology fellow, under supervision of a staff neuroradiologist with over 30 years of experience. VOI contours were subsequently submitted to a blinded medical imaging scientist (redacted/blinded for review) for texture analysis. Examples are shown in Figure 1.

First- and second-order statistical textural features were computed for each VOI and MRI sequence using MaZda software (version 4.6.0; Institute of Electronics, Technical University of Lodz, Lodz, Poland).¹⁰ First-order features included grey-level histogram mean, variance, skewness, kurtosis, and percentile values (1st to 99th). Second-order features included grey-level co-occurrence matrix (GLCM¹¹) and run-length matrix (RLM¹²) features (11 GLCM and 5 RLM features per sequence). Before computing GLCM and RLM features, signal intensities were normalised between $\mu \pm 3\sigma$ (where μ was the mean value of grey levels inside the VOI [or VOI subzone] and σ was the standard deviation).

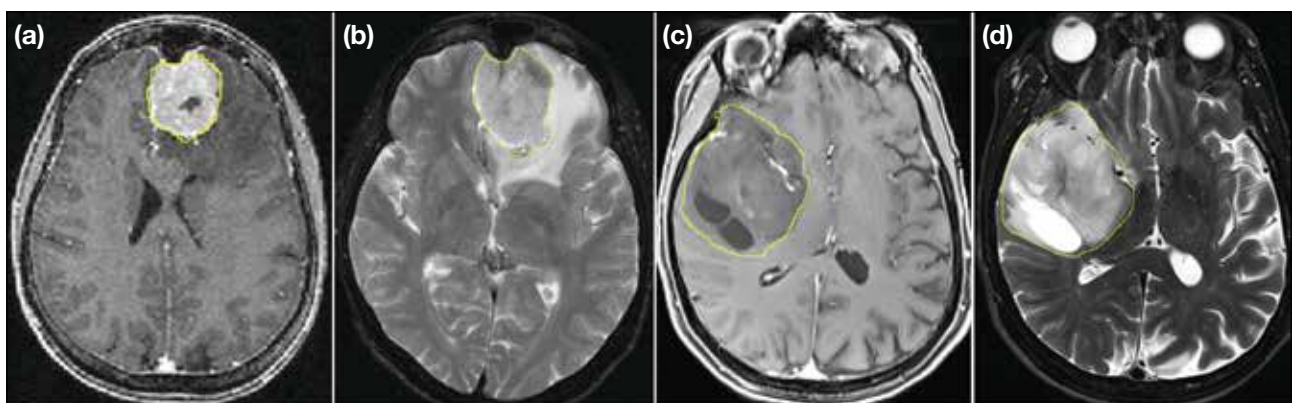

Figure 1. Manual segmentation in two sample patients. (a) T1-weighted post-contrast and (b) T2-weighted magnetic resonance imaging (MRI) sequences showing an extra-axial mass arising from the left frontal falx. (c) T1-weighted post-contrast and (d) T2-weighted MRI sequences from a different patient with a right anterior temporal mass.

and decimated to 32 grey levels to minimise inter-scanner variability.^{13,14}

Machine Learning and Classification

We used XGBoost,¹⁵ an open-source ML algorithm, to train models on the textural features extracted from T2WI, post-contrast T1WI, and their combination. Hyperparameters were tuned using an 100-trial Bayesian optimisation experiment via GPyOpt¹⁶ (<http://github.com/SheffieldML/GPyOpt>), guided by Gaussian process modelling and an exploration-exploitation heuristic. Each model was evaluated using stratified ten-fold cross-validation, repeated 10 times.¹⁷ The SHAP (Shapley Additive exPlanations) framework¹⁸ was used to estimate each feature's relative importance, normalised to sum to 1.0.

Statistical Analysis

Statistical analysis was performed using RStudio, an open-source software (version 1.3.1093; PBC, Boston [MA], US). Mann-Whitney *U* tests were used to compare IA and EA groups for each feature. Stepwise Holm-Bonferroni correction was applied for multiple comparisons.¹⁹ Model performance was assessed using accuracy, the area under the receiver operating characteristic curve (AUC), sensitivity, specificity, precision, and F1 score. ROC confidence intervals (95% CI) were calculated using 5000 bootstrap iterations, and AUC differences were assessed using DeLong's method.²⁰

Table 1. Demographics and histopathologies (n = 92).*

	Entire group	Intra-axial	Extra-axial
Overall	92 (100%)	70 (76%)	22 (24%)
Male sex	51 (55%)	46 (90%)	5 (10%)
Mean age, y	58.8	60.0	55.0
Histopathologies			
Glioblastoma		31 (44%)	0
Non-glioblastoma astrocytoma		10 (14%)	0
Oligodendroglioma		3 (4%)	0
Metastases		19 (27%)	2 (9%)
Neurenteric cyst		0	2 (9%)
Abscess		1 (1%)	0
Meningioma		0	15 (68%)
Schwannoma		0	3 (14%)
Other rare tumours†		6 (9%)	0

* Data are shown as No. (%), unless otherwise specified.

† Single occurrence each of astroblastoma, central neurocytoma, intra-axial chondrosarcoma, diffuse large B cell lymphoma, extramedullary plasmacytoma, and gliosarcoma.

RESULTS

A total of 92 lesions were analysed (70 IA and 22 EA). Table 1 summarises demographics and histopathological data. Glioblastomas (44%) and metastases (27%) were the most common diagnoses in the IA group, while meningiomas (68%) were the most common in the EA group. The patients aged from 23 to 84 years, with a mean age of 58.8 years. No significant difference was noted between groups (IA median, 62 years [interquartile range, 18] vs. EA median, 55 years [interquartile range, 10]; $p = 0.09$). Males were more common in the IA group (66% vs. 23%; $p < 0.01$).

Radiomic Features

Table 2 provides median and interquartile range values for individual 3D textural features. EA tumours showed higher histogram mean, kurtosis, and 10th and 50th percentiles on post-contrast T1WI, and lower skewness ($p < 0.001$ for all). On T2WI, only kurtosis was significantly higher in the EA group ($p < 0.001$), while the 90th and 99th percentiles were significantly lower ($p = 0.002$ and 0.001 , respectively).

Among the second-order features computed from post-contrast T1WI, GLCM correlation, sum of squares, sum variance, and sum entropy associated with EA tumours were significantly lower than those computed for the IA group ($p = 0.002$ for correlation and $p < 0.001$ for the rest; Table 2). The T1 GLCM sum average and difference variance were both significantly greater in EA tumours compared to the IA group ($p = 0.001$ and $p < 0.001$, respectively). Similar to post-contrast T1WI, the GLCM correlation, sum of squares, and sum variance features evaluated from T2 images were significantly lower than those in the IA group ($p < 0.001$ for each). The T2 GLCM difference variance was significantly greater in EA tumours compared to the IA group ($p < 0.001$). Among the group differences assessed for RLM features, none was found to be significant after Holm-Bonferroni correction for multiple comparisons (Table 2).

The classification performance metrics for each of the three ML models are summarised in Table 3. Receiver operating characteristic curves and feature attribution scores are depicted in Figures 2 to 4. The AUC for the identification of IA tumours was 0.91 (95% CI = 0.89-0.93; Figure 2a) for the model based on T1-weighted post-contrast MRI features, 0.81 (95% CI = 0.78-0.84; Figure 3a) based on T2-weighted MRI features, and 0.92 (95% CI = 0.90-0.94; Figure 4a) based on all features.

Table 2. Median values of 25 individual textural features used in machine learning classification.

	T1-weighted post-contrast features					T2-weighted features				
	Extra-axial		Intra-axial		p Value*	Extra-axial		Intra-axial		p Value*
	Median	IQR	Median	IQR		Median	IQR	Median	IQR	
Mean	2071	972	1452	556	<0.001	1559	954	2030	667	0.029
Variance	179305	160284	235027	239302	0.501	130296	204391	302109	404343	0.003
Skewness	-0.81	0.95	0.37	0.84	<0.001	-0.03	1.21	0.35	0.72	0.163
Kurtosis	1.56	2.53	-0.09	2.38	<0.001	1.15	1.85	-0.07	1.94	<0.001
1st percentile	739	394	651	286	0.006	651	558	924	526	0.017
10th percentile	1486	720	892	317	<0.001	1222	759	1326	538	0.238
50th percentile	2121	1045	1374	586	<0.001	1567	1076	1952	671	0.050
90th percentile	2531	1116	2137	939	0.011	2153	1322	2860	1117	0.002
99th percentile	3020	1177	2755	1004	0.047	2804	1209	3317	1084	0.001
Angular second moment	0.01	0.01	0.01	0.00	0.014	0.01	0.01	0.01	0.01	0.428
Contrast	14.98	4.72	12.49	7.21	0.045	9.40	6.00	7.76	5.65	0.014
Correlation	0.64	0.14	0.75	0.13	0.002	0.75	0.09	0.85	0.10	<0.001
Sum of squares	22.18	4.35	26.39	3.44	<0.001	24.48	2.81	25.87	1.60	<0.001
Inverse difference moment	0.36	0.12	0.36	0.13	0.844	0.45	0.13	0.52	0.16	0.050
Sum average	33.62	0.68	33.14	0.57	0.001	33.17	0.86	33.30	0.37	0.472
Sum variance	71.6	15.6	90.6	15.4	<0.001	85.4	12.5	95.2	7.9	<0.001
Sum entropy	1.49	0.04	1.55	0.05	<0.001	1.54	0.11	1.55	0.07	0.086
Entropy	2.30	0.18	2.32	0.20	0.186	2.14	0.27	2.08	0.24	0.312
Difference variance	7.94	2.64	5.95	2.73	<0.001	4.74	1.81	3.61	1.74	<0.001
Difference entropy	0.90	0.13	0.88	0.12	0.278	0.75	0.15	0.68	0.17	0.013
Run length non-uniformity	6962	14579	12927	18972	0.236	4938	8437	6768	18704	0.183
Grey-level non-uniformity	610	1535	1065	1576	0.495	429	902	749	2212	0.307
Long runs emphasis	1.64	0.55	1.66	0.61	0.887	2.05	1.32	2.96	2.99	0.038
Short runs emphasis	0.89	0.06	0.89	0.05	0.752	0.84	0.08	0.80	0.12	0.046
Fraction	0.85	0.09	0.85	0.09	0.974	0.79	0.11	0.72	0.18	0.045

Abbreviation: IQR = interquartile range.

* The Holm-Bonferroni corrected significance threshold was $p = 0.002$ ($0.05/25$). p Values below this threshold are shown in bold.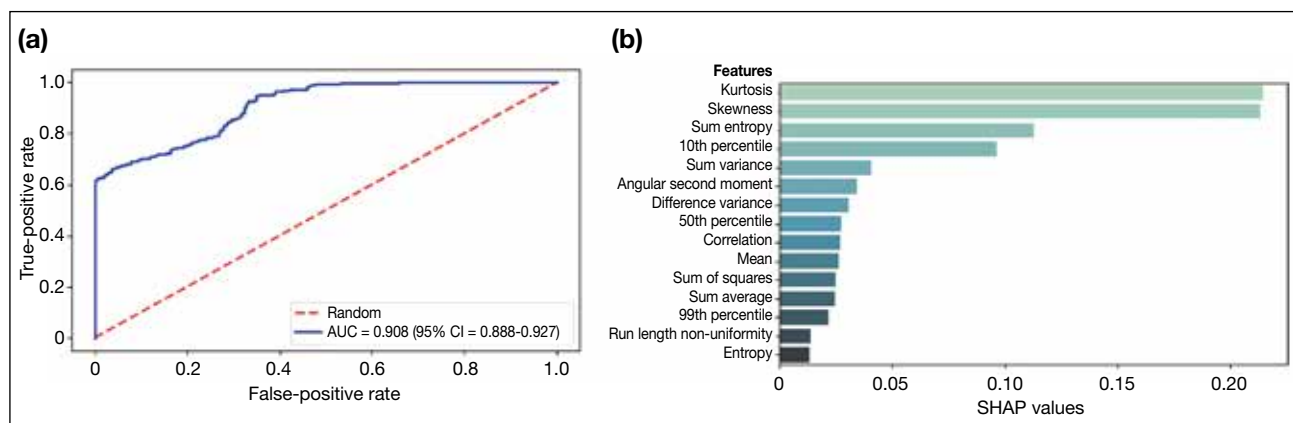 **Figure 2.** (a) Receiver operating characteristic curve showing the area under the curve (AUC) for the XGBoost model, and (b) SHAP (Shapley Additive exPlanations) feature importance plot for the same model trained on T1-weighted post-contrast magnetic resonance imaging textural features to identify intra-axial tumours. SHAP values are aggregated across samples and normalised to sum to 1.0.

Abbreviation: 95% CI = 95% confidence interval.

Table 3 shows that the three models (T1WI, T2WI, and combined) yielded AUCs that were significantly greater than 0.5 ($p < 0.0001$ for each comparison). The model produced by the T2WI features alone resulted in an AUC

that was significantly lower than the model produced by either the T1-weighted post-contrast or combined sequences ($p < 0.0001$ for each comparison). The combined model AUC was not significantly greater than

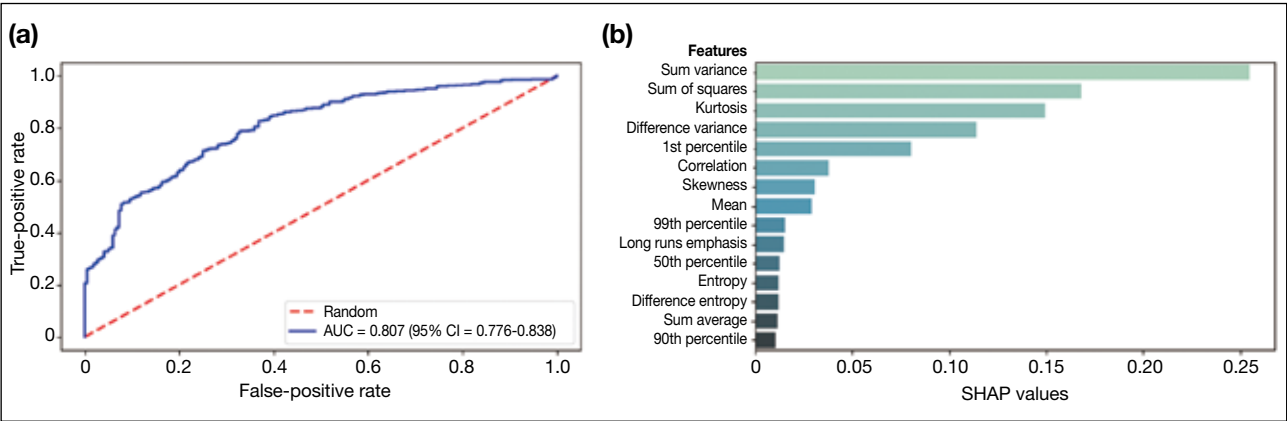

Figure 3. (a) Receiver operating characteristic curve showing the area under the curve (AUC) for the XGBoost model, and (b) SHAP (Shapley Additive exPlanations) feature importance plot for the same model trained on T2-weighted magnetic resonance imaging textural features to identify intra-axial tumours. SHAP values are aggregated across samples and normalised to sum to 1.0. Abbreviation: 95% CI = 95% confidence interval.

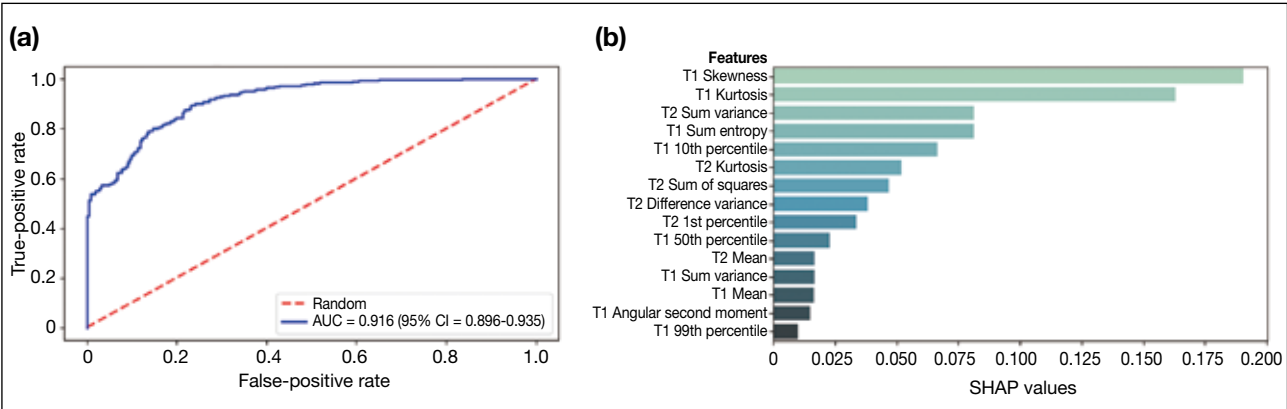

Figure 4. (a) Receiver operating characteristic curve showing the area under the curve (AUC) for the XGBoost model, and (b) SHAP (Shapley Additive exPlanations) feature importance plot for the same model trained on combined T1-weighted post-contrast and T2-weighted magnetic resonance imaging textural features to identify intra-axial tumours. SHAP values are aggregated across samples and normalised to sum to 1.0. Abbreviation: 95% CI = 95% confidence interval.

Table 3. Classification performance metrics for each magnetic resonance imaging textural feature of the machine learning model.*

Metric	T1-weighted post-contrast	T2-weighted	Combined
AUC	0.91 (0.89-0.93)	0.81 (0.78-0.84)	0.92 (0.90-0.94)
Accuracy	0.87 (0.85-0.89)	0.80 (0.77-0.83)	0.88 (0.85-0.90)
Sensitivity	0.95 (0.94-0.97)	0.93 (0.91-0.95)	0.95 (0.93-0.97)
Specificity	0.61 (0.55-0.68)	0.39 (0.33-0.45)	0.64 (0.57-0.70)
Precision	0.89 (0.86-0.91)	0.83 (0.80-0.85)	0.89 (0.87-0.92)
F1 score	0.92 (0.90-0.93)	0.88 (0.86-0.89)	0.92 (0.91-0.94)

Abbreviation: AUC = area under the receiver operating characteristic curve.

* Data are shown as scores (95% confidence intervals). 95% confidence intervals were estimated using bootstrap resampling procedures with 5000 iterations.

the T1 model alone ($p = 0.135$). All models had high sensitivity in identifying intra-axial tumours (>90% for each), but none achieved high specificity (39%-64%). Nevertheless, the models attained acceptable levels of accuracy (>80%) and precision (>88%).

The feature importance attribution profile associated with the model trained using T1-weighted post-contrast MRI features reveals that grey-level kurtosis, skewness, sum entropy, 10th (histogram) percentile, and sum variance contributed two thirds of the total proportional importance score (0.67/1.00) for this model (Figure 2b). Sum variance and kurtosis also contributed strongly

towards the total proportional importance of the T2-based model (0.40/1.00), with sum of squares, difference variance, and 1st percentile contributing an additional 0.36/1.00 towards the total proportional importance for the T2-based model (Figure 3b). In the combined model, the T1WI skewness, kurtosis, sum entropy, and 10th percentile were found to represent four of the five 'most important' features, contributing 0.50/1.00 of the total proportional importance (Figure 4b).

DISCUSSION

Classically described features of EA lesions include broad-based dural attachment, adjacent bony changes, formation of a cerebrospinal fluid cleft, deviation of pial vessels, and buckling of the grey-white junction.²¹ The most common primary EA lesions include meningiomas, schwannomas, pituitary adenomas, and Rathke's cleft cysts, all of which have characteristic locations and signal properties that can aid the radiologist's diagnosis.²¹ For example, pituitary adenomas always arise in the sella or suprasellar location and may be completely T1 hypointense, or may also contain areas of cystic change and haemorrhage, and demonstrate delayed enhancement. Conversely, primary IA lesions are dominated by gliomas and lymphoma, with gliomas showing an infiltrative T2/fluid attenuated inversion recovery hyperintense pattern of spread along white matter tracts, and lymphoma characterised by greater diffusion restriction of its solid component.

Nevertheless, lesions can be challenging to localise visually, especially if large and associated with mass effect or oedema. These cases may require advanced imaging such as MRI perfusion and spectroscopy. In certain morphologically complex cases, the tumour origin may not be known until after biopsy. Utilising all available data, including quantitative radiomic features, could potentially improve treatment planning and avoid unnecessary procedures. Another practical benefit of radiomic models, should they achieve parity with human readers, would be the ability to reduce the number of imaging sequences required (e.g., axial T2WI and post-contrast T1WI, as used in our study).

We analysed 3D radiomic features of brain tumours using a ML framework (XGBoost), which determined IA versus EA location with high accuracy and AUC. The textural features used in the present study have been well described.² The T1-weighted post-contrast model achieved a classification performance comparable to the combined T2WI and post-contrast T1WI model,

and both performed significantly better than the model trained on T2WI-based features alone.

Various studies have utilised ML for similar tasks with excellent results. In a meta-analysis of 29 ML studies in neuro-oncology focused on patient outcomes, tumour characterisation, and gene expression, Sarkiss and Germano⁴ reported a pooled sensitivity ranging from 78% to 98%, specificity from 76% to 95%, and greater accuracy compared to conventional imaging analysis in predicting clinical outcomes such as survival, high-versus low-grade tumours, and future progression. Tetik et al⁵ developed an automated deep learning model to distinguish among gliomas, meningiomas, and pituitary tumours, achieving over 88% on all performance metrics including sensitivity, specificity, and Matthews correlation coefficient. A direct comparison of two human readers, a traditional ML model and a deep ML in differentiating glioblastoma from solitary metastases yielded similar performance, with AUCs of 0.77 and 0.90 in human readers and 0.89 and 0.96 for the traditional and deep ML models, respectively.⁶ This study also highlighted the potential for robust generalisability with validation performed at a different institution, and greater inter-rater agreement between the ML models than the two human readers (albeit with differing levels of experience).⁶

Limitations

Our study has several limitations. While all three models demonstrated high sensitivity for identifying IA tumours (>90% for each), none achieved high specificity (T1: 61%, T2: 39%, and combined: 64%). This is most likely due to the case imbalance between the IA (n = 70) and EA (n = 22) groups, which can artificially raise the sensitivity and accuracy for predicting IA tumours. The imbalance reflects the incidence of these tumours²¹ and the nature of consecutive data acquisition. Second, the small sample size clearly limits the generalisability of our models. The current study was designed to assess whether MRI textural features contain sufficient predictive information for our XGBoost models to generate effective classifiers. Accordingly, the use of an established ten-fold cross validation method¹⁷ was appropriate for estimating the generalisation errors of the models trained on post-contrast T1WI, T2WI, and combined MRI features. This preliminary stage is distinct from the development and validation of a single model intended for clinical deployment, which would require a much larger dataset and evaluation on external or 'out-of-distribution' data.²² With improved

optimisation, increased sample size and external validation, specificity could be enhanced and such a model could theoretically augment or complement the radiologist's assessment in ambivalent cases. Finally, it should be noted that our dataset may be skewed towards aggressive or large lesions requiring resection, as we used a pathological reference standard. As a result, the extracted features could be skewed towards tumours that required resection, rather than asymptomatic lesions such as non-aggressive meningiomas.

CONCLUSION

A location-based ML classification model for differentiating IA from EA tumours is feasible based on this preliminary study, demonstrating good sensitivity. However, specificity was low to moderate, likely due to the imbalanced dataset. Further study with a more balanced cohort and external validation is required to optimise performance.

REFERENCES

- Gillies RJ, Kinahan PE, Hricak H. Radiomics: images are more than pictures, they are data. *Radiology*. 2016;278:563-77.
- Soni N, Priya S, Bathla G. Texture analysis in cerebral gliomas: a review of the literature. *AJNR Am J Neuroradiol*. 2019;40:928-34.
- Rudie JD, Rauschecker AM, Bryan RN, Davatzikos C, Mohan S. Emerging applications of artificial intelligence in neuro-oncology. *Radiology*. 2019;290:607-18.
- Sarkiss CA, Germano IM. Machine learning in neuro-oncology: can data analysis from 5,346 patients change decision making paradigms? *World Neurosurg*. 2019;124:287-94.
- Tetik B, Ucuzal H, Yaşar Ş, Çolak C. Automated classification of brain tumors by deep learning-based models on magnetic resonance images using a developed web-based interface. *Konuralp Med J*. 2021;13:192-200.
- Bae S, An C, Ahn SS, Kim H, Han K, Kim SW, et al. Robust performance of deep learning for distinguishing glioblastoma from single brain metastasis using radiomic features: model development and validation. *Sci Rep*. 2020;10:12110.
- Fetit AE, Novak J, Rodriguez D, Auer DP, Clark CA, Grundy RG, et al. Radiomics in paediatric neuro-oncology: a multicentre study on MRI texture analysis. *NMR Biomed*. 2018;31:e3781.
- Payabvash S, Aboian M, Tihan T, Cha S. Machine learning decision tree models for differentiation of posterior fossa tumors using diffusion histogram analysis and structural MRI findings. *Front Oncol*. 2020;10:71.
- Cho SJ, Sunwoo L, Baik SH, Bae YJ, Choi BS, Kim JH. Brain metastasis detection using machine learning: a systematic review and meta-analysis. *Neuro Oncol*. 2021;23:214-25.
- Szczypiński PM, Strzelecki M, Materka A, Klepaczek A. MaZda—a software package for image texture analysis. *Comput Methods Programs Biomed*. 2009;94:66-76.
- Haralick RM, Shanmugam K, Dinstein IH. Textural features for image classification. *IEEE Trans Syst Man Cybern*. 1973;6:610-21.
- Galloway MM. Texture analysis using gray level run lengths. *Comput Graph Image Process*. 1975;4:172-9.
- Collewet G, Strzelecki M, Mariette F. Influence of MRI acquisition protocols and image intensity normalization methods on texture classification. *Magn Reson Imaging*. 2004;22:81-91.
- Materka A, Strzelecki M, Lerski R, Schad L. Feature evaluation of texture test objects for magnetic resonance imaging. In: Pietikäinen MK, editor. *Texture Analysis in Machine Vision*. World Scientific; 2000: 197-206.
- Chen T, Guestrin C. XGBoost: A Scalable Tree Boosting System. In: *Proceedings of the 22nd ACM SIGKDD International Conference on Knowledge Discovery and Data Mining*. 2016 Aug 13-17; New York, USA: Association for Computing Machinery; 2016: 785-94.
- Thornton C, Hutter F, Hoos HH, Leyton-Brown K. Auto-WEKA: combined selection and hyperparameter optimization of classification algorithms. In: *Proceedings of the 19th ACM SIGKDD International Conference on Knowledge Discovery and Data Mining*. 2013 Aug 11-14; New York, US: Association for Computing Machinery; 2013: 847-55.
- Kohavi R. A study of cross-validation and bootstrap for accuracy estimation and model selection. In: *Proceedings of the 14th international joint conference on Artificial intelligence—Volume 2*. 1995 Aug 20-25; San Francisco [CA], US: Morgan Kaufmann Publishers Inc; 1995: 1137-43.
- Lundberg S, Lee SI. A unified approach to interpreting model predictions. *Adv Neural Inf Process Syst*. 2017;30:4765-74.
- Holm S. A simple sequentially rejective multiple test procedure. *Scand J Stat*. 1979;6:65-70.
- DeLong ER, DeLong DM, Clarke-Pearson DL. Comparing the areas under two or more correlated receiver operating characteristic curves: a nonparametric approach. *Biometrics*. 1988;44:837-45.
- Young RJ, Knopp EA. Brain MRI: tumor evaluation. *J Magn Reson Imaging*. 2006;24:709-24.
- Collins GS, Moons KG, Dhiman P, Riley RD, Beam AL, Calster BV, et al. TRIPOD+AI statement: updated guidance for reporting clinical prediction models that use regression or machine learning methods. *BMJ*. 2024;385:e078378.